PREPAREREN VARKENSHART

L.L.R. van der Pijl
AIOS Thoraxchirurgie

Anatomie Schematisch



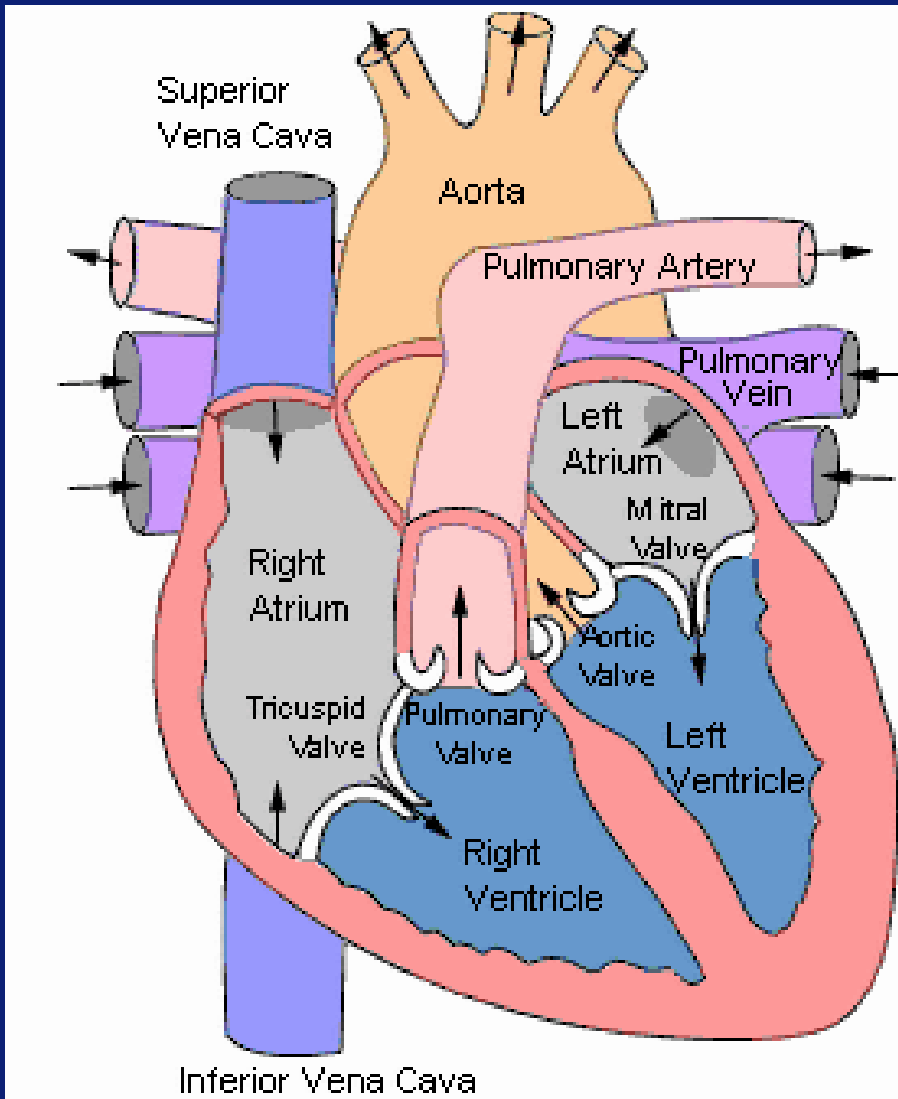

Veneuze toevoer

Vena cava superior

Vena cava inferior

Longcirculatie

Rechter ventrikel

Arteria pulmonalis

Vena pulmonalis

Linker ventrikel

Aorta

Coronairen

Halsvaten

Anatomie illustratie



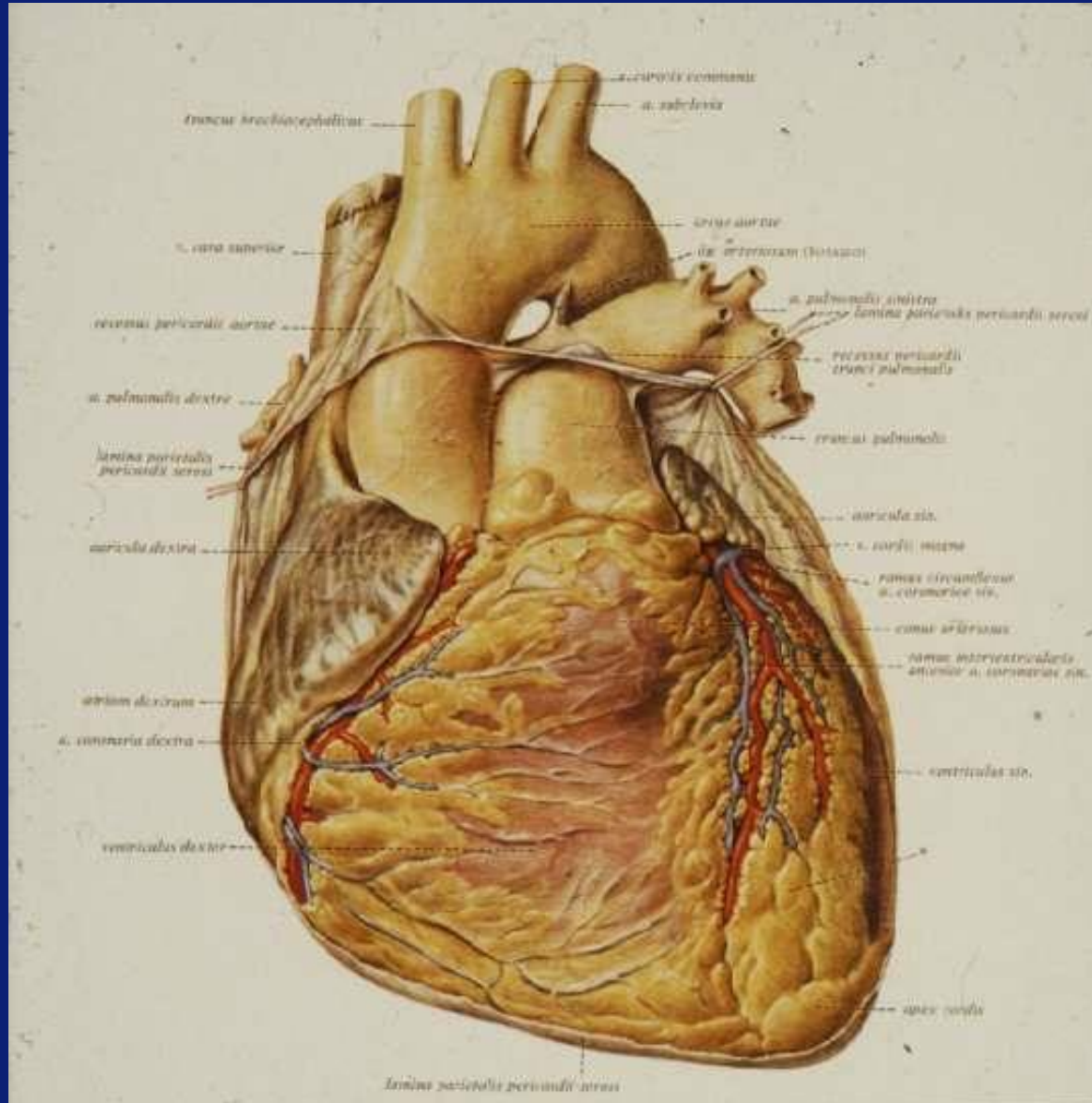

Coronair arteriën

Coronair ostium

Linker coronair arterie

Hoofdstam

LAD

Circumflex

Rechter coronair arterie

Dominantie



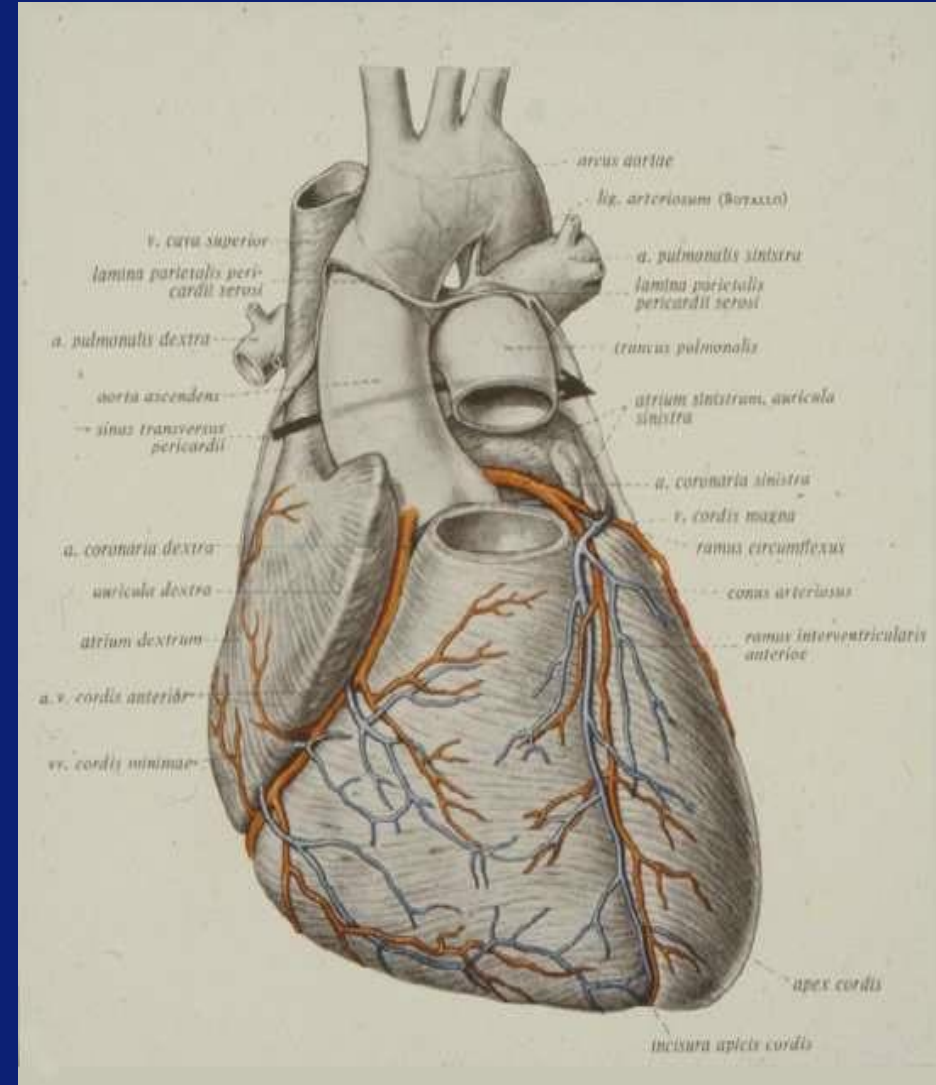

Hartkleppen schematisch



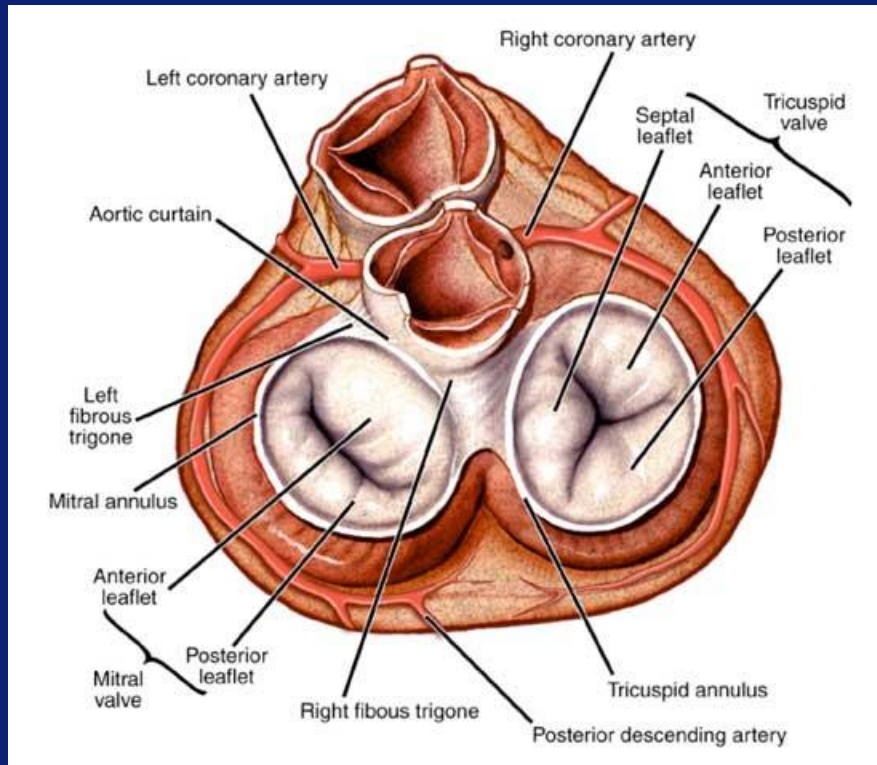

Tricuspidalisklep

Pulmonalisklep

Mitralisklep

Aortaklep

Hartkleppen illustratie

• AORTIC and MITRAL VALVE ANATOMY



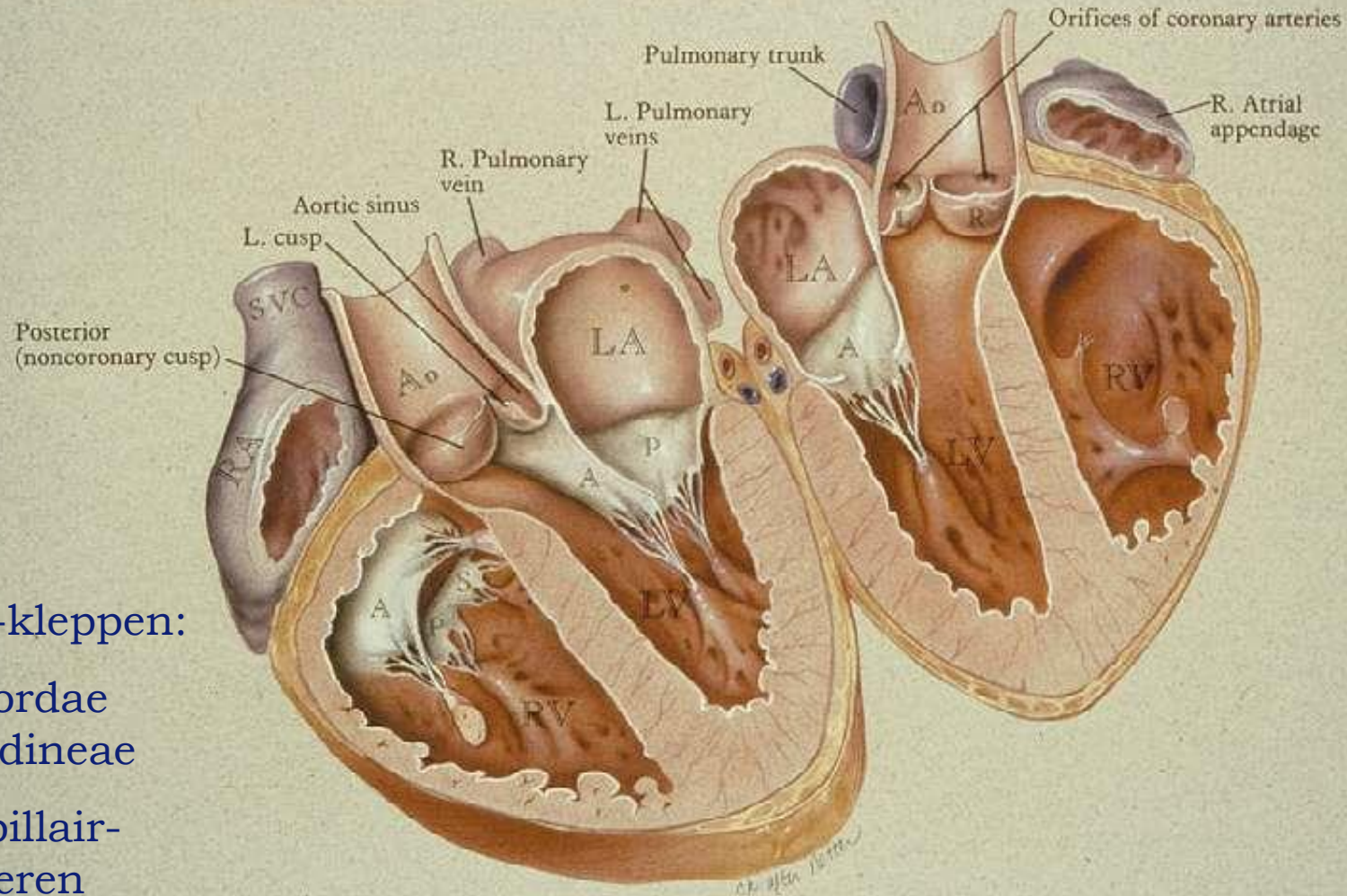

AV-kleppen:

Chordae
tendineae

Papillair-
spieren

Structuren varkenshart

Linker ventrikel

Rechter ventrikel

Apex

Vena cava superior / inferior

Rechter atrium

Linker atrium

AV-groef links en rechts

Linker coronair arterie

LAD

Circumflex

Rechter coronair arterie (RDP)

Aorta

Coronaire ostia

Arteria pulmonalis

Tricuspidalis klep

Mitralisklep

Pulmonalis klep

Aortaklep

Ventrikel wand

Ventrikel septum

Vaatwand aorta

Sinus coronarius

Sinusknoop

AV-knoop

???